Published online 2020 June 8.

A Case Report of a Large Left Atrial Myxoma with Unusual Attachment and Simultaneous Embolization to the Brain

Atefeh Ghareghani¹, Omid Esmaeili², Marzieh Nikparvar ^[], ^{*}, Hossein Montazerghaem ^[] and Tasnim Eghbal Eftekhaari ³

¹Cardiovascular Research Center, Hormozgan University of Medical Sciences, Bandar Abbas, Iran

³Molecular Medicine Research Center, Hormozgan Health Institute, Hormozgan University of Medical Sciences, Bandar Abbas, Iran

Corresponding author: Cardiovascular Research Center, Hormozgan University of Medical Sciences, Bandar Abbas, Iran. Email: nikparvarheart1@gmail.com

Received 2019 December 21; Revised 2020 April 29; Accepted 2020 May 05.

Abstract

Introduction: Cardiac myxomas are the most common primary tumors of the heart with high embolic potential.

Case Presentation: We present a young man with progressing stroke and atrial myxoma in an unusual site from the left upper pulmonary vein.

Conclusions: Intravenous (IV) thrombolysis can be safe in patients with intracardiac myxoma and CNS embolization after good case selection. However, further studies are needed for better decision-making.

Keywords: Thrombolysis, Stroke, Cardiac Myxoma

1. Introduction

Primary cardiac tumors are very rare (1) and have a high embolic potential, including embolization of the cerebral vessels (2). Cardiac myxomas are the most common primary tumors of the heart. These tumors are most commonly found in the left atrium, followed by the right atrium and are usually attached to the interatrial septum. The incidence of this tumor peaks at 40 to 60 years of age with a female preponderance (1).

Cerebral infarction is a rare presentation of myxomas (3). A very small number of cases of administration of IV thrombolysis in this situation have been previously reported (4, 5).

2. Case Presentation

A 36-year-old man presented with facial deviation and left-sided hemiparesis and transient decrease in the level of consciousness for one hour before hospitalization.

He had no significant past medical history. He was a cigarette smoker and addicted to opium and marijuana.

On admission, his blood pressure was 100/70, and his heart rate was 80 beats per minute with sinus rhythm. Neurological examination showed normal mental status and left central facial palsy with slurred speech. Muscle power was 3/5 in the left upper and lower extremities. Plantar reflex was upward on the left side and downward on the right side.

The rest of the physical examination was unremarkable. During hospitalization, serial physical examinations were in favor of progressing stroke.

An emergency brain CT scan without contrast was obtained. No ischemic or hemorrhagic lesion was detected on the CT scan. IV thrombolysis was administered with the impression of a stroke in evolution by the neurologist. Alteplase with a dose of 0.9 mg/kg, 90% in bolus dose, and remnant over 1 hour via IV line was infused.

The patient's symptoms alleviated on the second day. Cardiologic consult was done to evaluate the risk factors for embolic cerebrovascular accident (CVA).

A large heterogeneous mobile mass with the possibility of attachment to the lateral wall of the left atrium was detected on transthoracic echocardiography 2D (Figure 1).

LVEF (left ventricular ejection fraction) and other parameters were normal, so a transesophageal echocardiography (TEE) was recommended by the echocardiographic fellow.

TEE was performed and showed a large convoluted mass with an area of at least 6.5 cm^2 , but no definite stalk

Copyright © 2020, Hormozgan Medical Journal. This is an open-access article distributed under the terms of the Creative Commons Attribution-NonCommercial 4.0 International License (http://creativecommons.org/licenses/by-nc/4.0/) which permits copy and redistribute the material just in noncommercial usages, provided the original work is properly cited.

²School of Medicine, Hormozgan University of Medical Sciences, Bandar Abbas, Iran

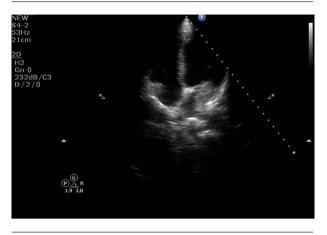

Figure 1. 2D transthoracic echocardiography shows a large heterogeneous mass with the possibility of attachment to the lateral wall of the left atrium

attachment was detected (Figure 2).

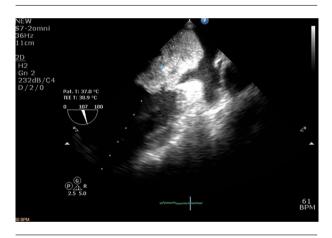

Figure 2. Transesophageal echocardiography shows a heterogenous convoluted mass with an area of at least 6.5 cm^2 protruding to the left ventricle through the mitral valve

The patient was a candidate for cardiac surgery to prevent the obstruction of the left atrium or other embolic events.

In the same hospital, total mass excision was done by the surgeon, and the mass was sent for histopathological examination. The post-operative diagnosis was a large left atrial myxoma with attachment to the origin of the left upper pulmonary vein.

3. Discussion

In all patients with a presentation of embolization, cardiac origin should be considered as a possible cause (3). Primary cardiac tumors are very rare, and more than 80% of them are benign. Myxoma is the most common benign tumor in adults (1).

More than 80% of the myxomas are found in the left atrium, followed by the right atrium (10% - 20%) and the right and left ventricles with peaks at 40 - 60 years of age and a female to male ratio of 3:1. Myxomas are usually attached to the interatrial septum close to the fossa ovalis (1).

Studies show high embolic potential of intracardiac tumors, 19.8% preoperative, 35% of all LA myxomas, and 10.2% of all commonly have a CNS effect (2, 6).

Some retrospective studies found no relationship between mortality or embolic event and implantation site (2). Other studies showed that atypical location independently associates with an increased risk of embolic complications (5). Unusual site attachment was reported in a few cases. For example, attachment to Acute myeloid leukemia AML, lymphoid-associated antigens LAA, junction of the lateral atrial wall, and mitral annulus have been reported (7, 8).

In our case, the myxoma was attached to the origin of the left upper pulmonary vein.

Intravenous thrombolysis is an acceptable therapy for ischemic stroke within 3.5 - 4 hours of onset of symptoms (7). However, no guideline has discussed this treatment option in patients with embolic stroke caused by cardiac tumors.

There are a few case reports of administering IV thrombolysis and its outcomes in patients with atrial myxoma and stroke (4, 5, 9-14).

Some have reported successful thrombolysis (10-12, 14), while others have reported complications (5, 12).

In our case, the patient was a young male presenting with stroke in evolution. In this case, IV thrombolysis was safe and effective without any complication. Unusual attachment site of the myxoma to the origin of the left upper pulmonary vein was found after echocardiography and cardiac surgery as a potential cause of embolization.

A review of the case reports in Table 1 shows that using IV thrombolysis is safe in patients with intracardiac myxoma and CNS embolization after good case selection. However, further studies are needed for better decisionmaking.

Supplementary Material

Supplementary material(s) is available here [To read supplementary materials, please refer to the journal website and open PDF/HTML].

Fable 1. Reviewed Case Reports Using IV Thrombolysis in Patients with Stroke due to Cardiac Myxoma					
Reference	Age/Sex	Year	OSTT	ICH	Outcome
Chong et al. (12)	74/F	2005	180	Yes	Aphasia
Ibrahim et al. (9)	51/M	2006	84	No	Complete recovery
Ong and Chang (10)	22/F	2010	125	No	No complication
Nagy et al. (11)	26/M	2009	105	No	Minimal hand weakness
Nishimura et al. (13)	72/M	2010	100	No	Lt lower extremity weakness
Abe et al. (14)	70/M	2011	32	No	Complete recovery
Sun et al. (4)	45/M	2011	172	No	Motor aphasia and right hemiparesis
Kulkarni et al. (5)	69/F	2014	90	Yes	Mild distal left hand weakness
This case	36/M	2017	120	No	Complete recovery

Abbreviation: OSTT, onset of symptoms to thrombolytic therapy.

Footnotes

Authors' Contribution: Study concept and design: Atefeh Ghareghani and Omid Esmaeili; drafting of the manuscript: Marzieh Nikparvar; critical revision of the manuscript for important intellectual content: Hossein Montazerghaem and Tasnim Eghbal Eftekhaari.

Conflict of Interests: The authors declare no conflicts of interests.

Funding/Support: There was no funding/support.

Patient Consent: Informed Consent signed by the participant.

References

- Lenihan DJ, Yusuf SW. Tumors affecting the cardiovascular system. Braunwalds heart disease. 10th ed. Philadelphia: Elsevier; 2015. p. 1863– 5.
- 2. Dias RR, Fernandes F, Ramires FJA, Mady C, Albuquerque CP, Jatene FB. Mortality and Embolic Potential of Cardiac Tumors. *Arquivos Brasileiros de Cardiologia*. 2014. doi: 10.5935/abc.20140096.
- Humuruola G, Yuan S. Stroke of a cardiac myxoma origin. Revista Brasileira de Cirurgia Cardiovascular. 2015. doi: 10.5935/1678-9741.20150022.
- Sun MC, Tai HC, Lee CH. Intravenous Thrombolysis for Embolic Stroke due to Cardiac Myxoma. *Case Rep Neurol.* 2011;3:21–6. doi: 10.1159/000324095. [PubMed: 21468176]. [PubMed Central: PMC3064861].
- Kulkarni GB, Yadav R, Mustare V, Modi S. Intravenous thrombolysis in a patient with left atrial myxoma with acute ischemic stroke. *Ann Indian Acad Neurol.* 2014;**17**(4):455–8. doi: 10.4103/0972-2327.144038. [PubMed: 25506173]. [PubMed Central: PMC4251025].
- Thyagarajan B, Kumar MP, Patel S, Agrawal A. Extracardiac manifestations of atrial myxomas. J Saudi Heart Assoc. 2017;29(1):37-43.

doi: 10.1016/j.jsha.2016.07.003. [PubMed: 28127217]. [PubMed Central: PMC5247297].

- Turhan S, Kilickap M, Candemir B, Berkalp B, Eren NT, Akgun G. Three unusual myxomas originating from the left atrial appendage: a case report. *J Am Soc Echocardiogr.* 2005;18(6):694. doi: 10.1016/j.echo.2004.08.011. [PubMed: 15947777].
- Kiran U, Irpachi K, Makhija N, Chowdhury UK. Unusual Attachment of Left Atrial Myxoma: Role of Transesophageal Echocardiography. *Journal of Perioperative Echocardiography*. 2016;4(1):30–3. doi: 10.5005/jp-journals-10034-1050.
- Ibrahim M, Iliescu C, Safi HJ, Buja ML, McPherson DD, Fuentes F. Biatrial myxoma and cerebral ischemia successfully treated with intravenous thrombolytic therapy and surgical resection. *Tex Heart Inst J.* 2008;35(2):193–5. [PubMed: 18612442]. [PubMed Central: PMC2435448].
- Ong CT, Chang RY. Intravenous thrombolysis of occlusion in the middle cerebral and retinal arteries from presumed ventricular myxoma. *Stroke Res Treat*. 2010;**2011**:735057. doi: 10.4061/2011/735057. [PubMed: 21151657]. [PubMed Central: PMC2997343].
- Nagy CD, Levy M, Mulhearn T, Shapland M, Sun H, Yuh DD, et al. Safe and effective intravenous thrombolysis for acute ischemic stroke caused by left atrial myxoma. J Stroke Cerebrovasc Dis. 2009;18(5):398–402. doi: 10.1016/j.jstrokecerebrovasdis.2008.11.012. [PubMed: 19717026].
- Chong JY, Vraniak P, Etienne M, Sherman D, Elkind MS. Intravenous thrombolytic treatment of acute ischemic stroke associated with left atrial myxoma: a case report. *J Stroke Cerebrovasc Dis*. 2005;14(1):39–41. doi: 10.1016/j.jstrokecerebrovasdis.2004.09.002. [PubMed: 17903996].
- Nishimura H, Nakajima T, Ukita T, Tsuji M, Miyake H, Ohmura T, et al. A case of acute cerebral infarction associated with left atrial myxoma treated by intravenous tissue plasminogen activator. *Nosotchu*. 2010;**32**(2):156–62. doi: 10.3995/jstroke.32.156.
- Abe M, Kohama A, Takeda T, Ishikawa A, Yamada Y, Kawase Y, et al. Effective intravenous thrombolytic therapy in a patient with cerebral infarction associated with left atrial myxoma. *Intern Med.* 2011;50(20):2401-5. doi: 10.2169/internalmedicine.50.5545. [PubMed: 22001475].